## WHAT IS YOUR DIAGNOSIS?

A 57-year-old female patient presented to the Dentistry Department with tumor on the upper lip. A macroscopic examination revealed a well-circumscribed, smooth, firm, round nodule with a diameter of 0.5 cm (Fig. 1). Histologically, it was composed of anastomos-

ing duct-like or trabecular structures lined by a single

or double layer of columnar cells (Fig. 2), which were im-

munoreactive to cytokeratin CK7 (Fig. 3), CD117 (Fig. 4) and S100 protein (Fig. 5). The histological texture and immunohistochemical characteristics of primary tumor, localized in the neighbourhood, excised 2 years earlier were similar to the microscopic picture of the presented neoplasm.

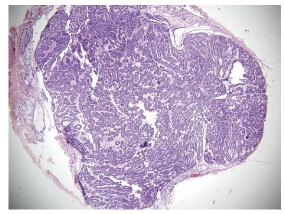

Fig. 1. Histological picture of tumor on the upper lip. HE. Low magnification

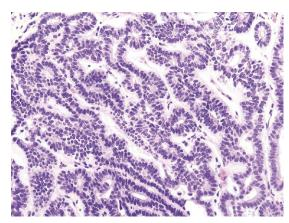

Fig. 2. Histological picture of tumor on the upper lip. HE. High magnification

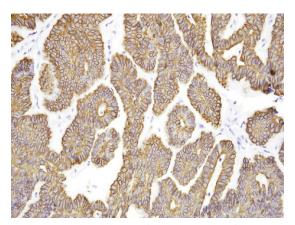

Fig. 3. Immunohistochemical reaction to cytokeratin 7

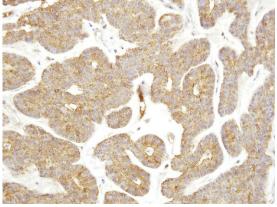

Fig. 4. Immunohistochemical reaction to CD117

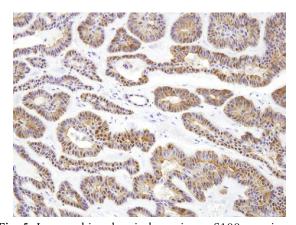

Fig. 5. Immunohistochemical reaction to S100 protein

Dariusz Tyralik<sup>1</sup>, Aneta Dzierwa-Gawron<sup>2</sup>, Janusz Ryś<sup>3</sup> <sup>1</sup>Department of Pathology, Edward Szczeklik Memorial Specialist Hospital, Tarnów, Poland <sup>2</sup>Outpatient Department of Maxillofacial Surgery,

SPZOZ, Tarnów, Poland

<sup>3</sup>Department of Tumor Pathology, Centre of Oncology - Maria Sklodowska-Curie Memorial Institute, Kraków Branch, Poland

Answers should be sent to the Editorial Office by 31.03.2013. The correct answer will be announced in the next issue of the Polish Journal of Pathology. All participants with the highest number of correct answers to the quizzes published in vol. 63 (4 issues) will be entered into the prize draw for a book.